

Bizarre Shaped Ulcers on the Abdomen - What's the Diagnosis: A Quiz

Authried, Georg; Svendsen, Mathias Tiedemann

Published in:
Forum for Nordic Dermato-Venereology

Publication date:
2021

Document version:
Accepted manuscript

Document license:
CC BY-NC

Citation for published version (APA):
Authried, G., & Svendsen, M. T. (2021). Bizarre Shaped Ulcers on the Abdomen - What's the Diagnosis: A Quiz. *Forum for Nordic Dermato-Venereology*, 26(1), 29-30. <http://www.medicaljournals.se/forum/articles/26/1/11-12.pdf>

Go to publication entry in University of Southern Denmark's Research Portal

Terms of use

This work is brought to you by the University of Southern Denmark.
Unless otherwise specified it has been shared according to the terms for self-archiving.
If no other license is stated, these terms apply:

- You may download this work for personal use only.
- You may not further distribute the material or use it for any profit-making activity or commercial gain
- You may freely distribute the URL identifying this open access version

If you believe that this document breaches copyright please contact us providing details and we will investigate your claim.
Please direct all enquiries to puresupport@bib.sdu.dk

Title page

Article type: Forum for Nordic Dermato-Venereology; Quiz Section

Factitious Dermatitis: A Quiz

Georg Authried MD¹ & Mathias Tiedemann Svendsen MD Ph.D.²

(1) Dermatologist, Landeskrankenhaus Amstetten, Amstetten, Austria

(2) Department of Dermatology and Allergy Centre, Odense University Hospital & Institute of Clinical Research, University of Southern Denmark, Odense, Denmark

Title of the journal: Forum for Nordic Dermato-Venereology

Correspondance: Georg Authried, Landeskrankenhaus Amstetten, Krankenhausstrasse 21, 3300 Amstetten, Austria.

E-mail: georg.authried@amstetten.lknoe.at, phone no. +43 7472 9004 - 16123

Conflicts of interests and funding: The authors declare no conflicts of interests.

A 56-year-old, Caucasian male suffering from metabolic syndrome, dilated cardiomyopathy and depression, was admitted to the medical ward due to exsiccosis and progressive cardiac failure.

The patient presented with deep skin ulcerations on the abdominal area and was therefore referred to the hospital dermatologist.

On first visit the ulcerations on the abdominal area presented with deep skin defects, partially with a scarring border and a bizarre pattern (Figs. 1-2). The patient reported that he was suffering from stress-, familial-, health- and work-related problems and admitted being in an over-constrained situation. The dermatologist suspected an association between the skin symptoms and psychological stress.

What is the diagnosis? See next page for answer.

Diagnosis: Factitious Dermatitis

Factitious dermatitis (synonym: dermatitis artefacta or dermatitis factitia) is a skin condition where skin lesions are caused by the patient through scratching or self-harm in some cases. It is a psycho-cutaneous disorder, with unknown incidence and prevalence. The condition should be taken into consideration in the presence of bizarre clinical findings without obvious alternative diagnosis [1]. Interestingly, recovery rather seems to occur when the patient's life circumstances are changed, as it is superior to what any other medical treatment can achieve [2]. A combined treatment approach with a multi-professional team consisting of dermatologists, psychologists and psychiatrists is recommended [3, 4].

A skin punch biopsy from the area affected revealed histological findings with blistering, an inflammatory infiltrate, ruptured collagen fibres, and elongated vertically aligned keratinocytic nuclei. The patient was referred to a clinical psychologist and reported some relief. The wounds were treated with occlusive dressing, however, the patient removed the bandages and continued to scab the skin. The lesions never healed and persisted for the patient's remaining lifetime. He died one year after admission due to cardiac failure.

Due to a thorough medical history, the patient admitted he generated the skin symptoms.

The words of late professor William Osler (1849-1919) still holds true: „*Listen to the patient. He is telling you the diagnosis*“ [5].

(1)

Literature:

1. Kansal NK. Dermatitis Artefacta: An Update. *Skinmed*. 2019 Sep 1;17(5):311-316.
2. Sneddon I, Sneddon J. Self-inflicted injury: a follow-up study of 43 patients. *Br Med J*. 1975 Aug 30;3(5982):527-30.
3. Mohandas P, Bewley A, Taylor R. Dermatitis artefacta and artefactual skin disease: the need for a psychodermatology multidisciplinary team to treat a difficult condition. *Br J Dermatol*. 2013 Sep;169(3):600-6.
4. Lavery MJ, Stull C, McCaw I, Anolik RB. Dermatitis artefacta. *Clin Dermatol*. 2018 Nov-Dec;36(6):719-722.

5. Pitkin RM. Listen to the patient. BMJ. 1998 Apr 18;316(7139):1252.



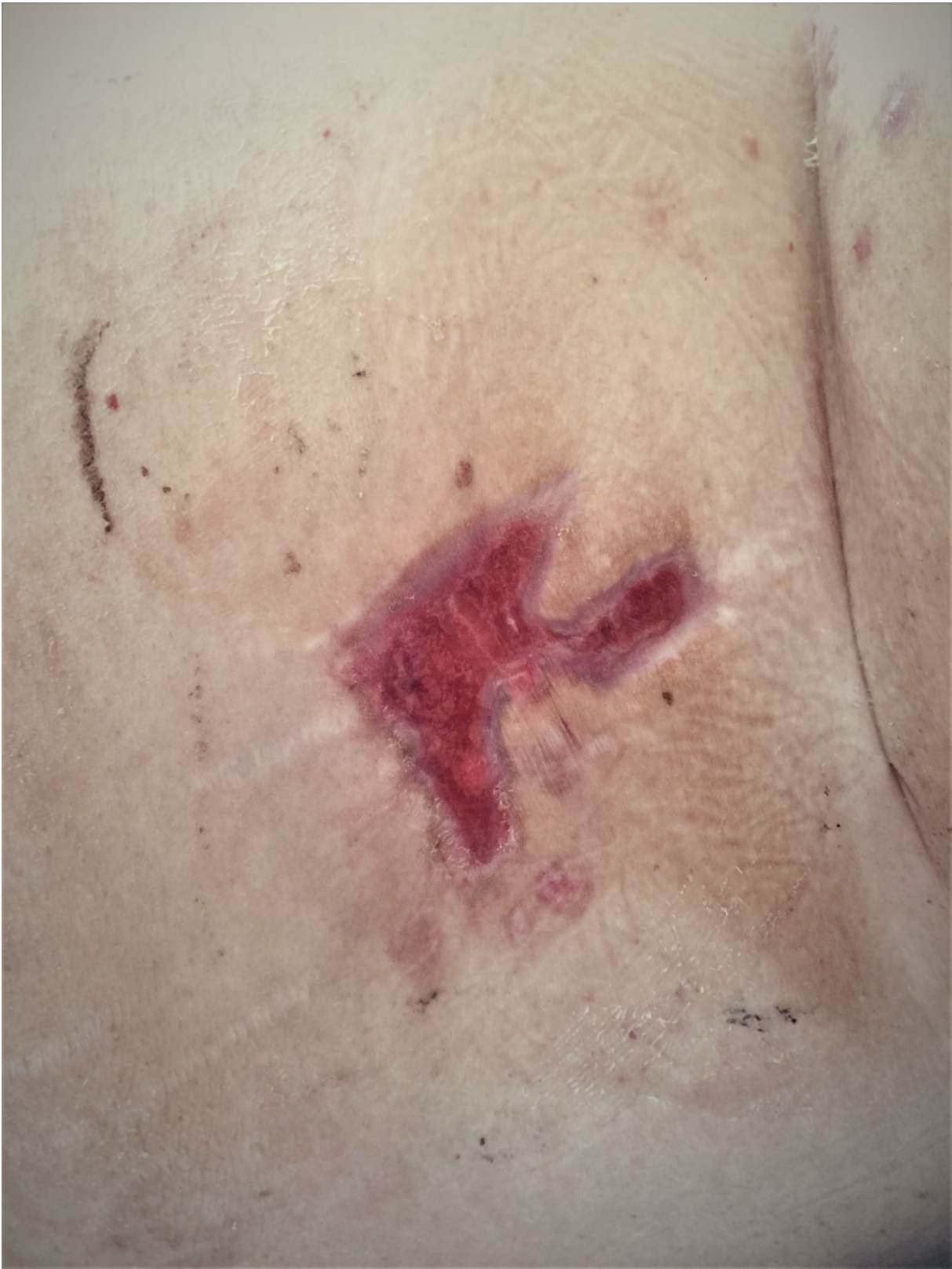

Fig. 1. Ulcer with bizarre-shaped arrow like border on the lower abdomen.



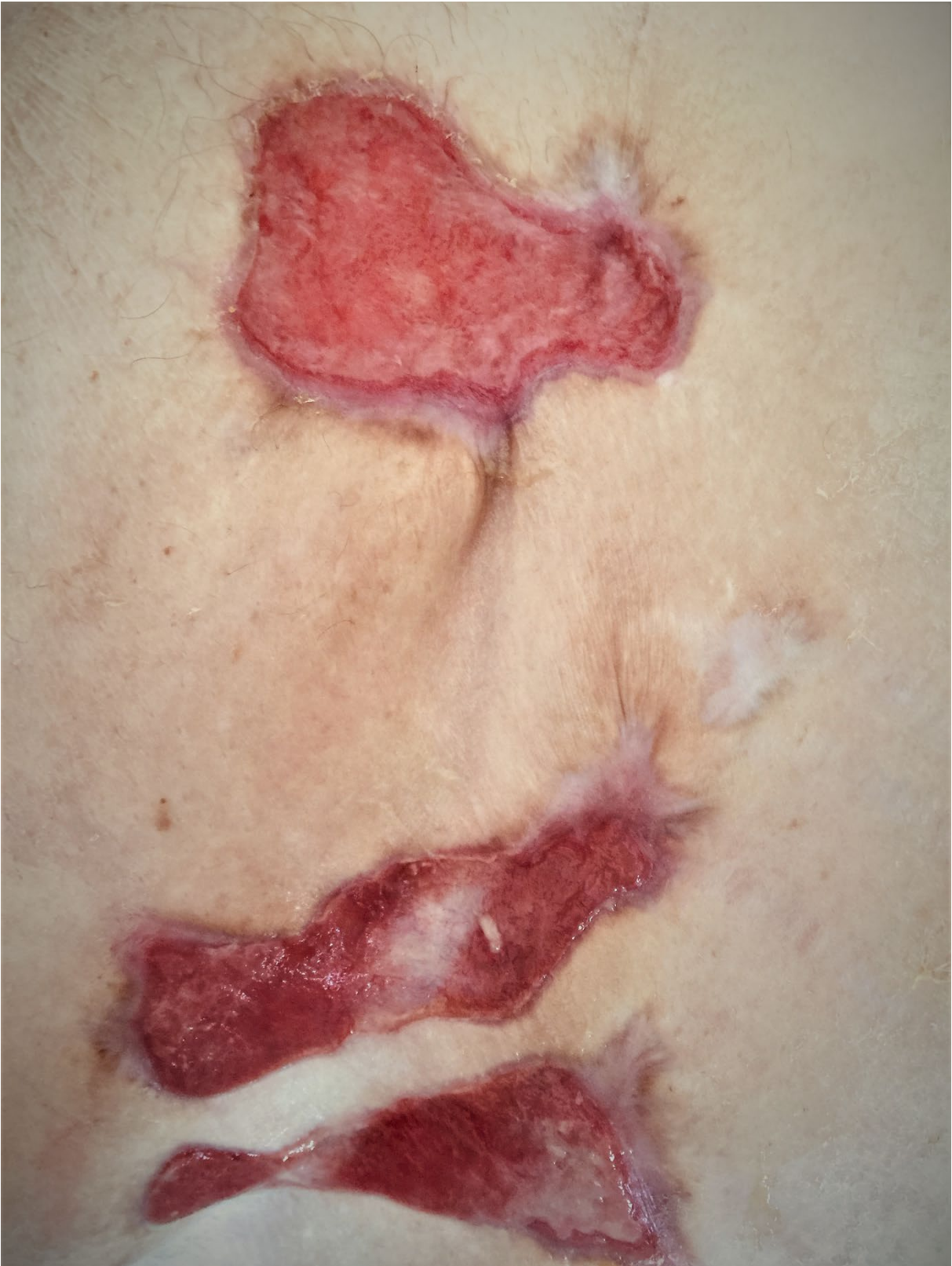

Fig. 2. Scarring and bizarre-shaped ulcers on the upper abdomen.